



RenoVō® CASE STUDY: HOOF INJURY

PATIENT: VF BLOOD BROTHERS



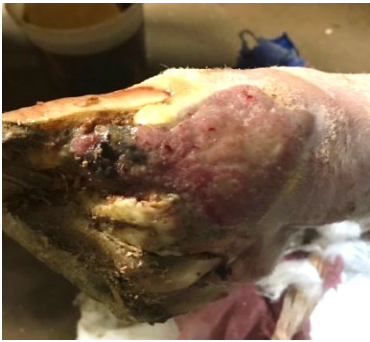

Case presentation: On June 6, 2018, a Long yearling Quarter Horse race horse kicked a weak beam of a stall and torn his left front hoof as he was pulling back. The horse was treated with antibiotics and casted for 2 weeks. The injury persisted and showed sign of infection. On June 25, 2018, a 3.0 cc of RenoVō® allograft was implanted at the discretion of the veterinarian around the lesion and distributed subcutaneously around the wound edges.



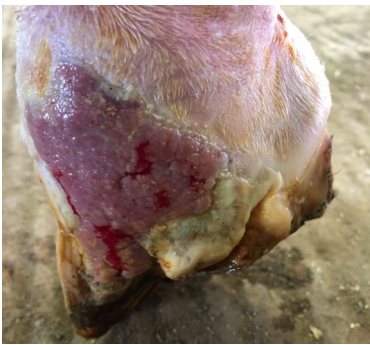

On July 3, 2018, only 1 week following the implantation of RenoVō®, the infection resolved, the wound was re-epithelializing and had significantly decreased in size. Standard wound dressing, with bandage changes was performed as needed by the owner at the recommendation of the attending veterinarian.



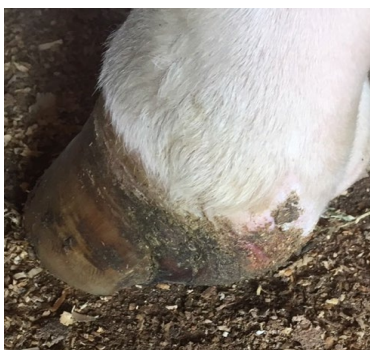

On August 15, 2018, 6 weeks later, the wound was healed, and the hoof wall and sole were growing back.



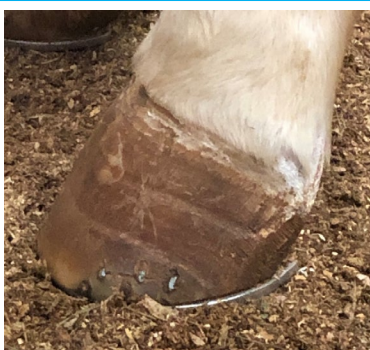

On February 21, 2019, 8 Months following the RenoVō® implantation, the hoof injury was completely resolved. The horse had grown back a strong and healthy hoof. VF Blood Brothers has been back to racing again and has won multiples races.